HOW I DO IT

Photoselective vaporization of the prostate in office and outpatient settings

Brian D. Rosenthal, DO,¹ Joseph V. DiTrolio, MD² ¹Urological Associates of Montgomery County, East Norriton, Pennsylvania, USA ²Section of Urology/Department of Surgery UMDNJ/New Jersey Medical School, New Jersey, USA

ROSENTHAL BD, DITROLIO JV. Photoselective vaporization of the prostate in office and outpatient settings. The Canadian Journal of Urology. 2012; 19(2):6223-6226.

The 980 nm/1470 nm diode laser represents the latest in laser technology for photovaporization of the prostate. Surgeons have already used this device in both inpatient and outpatient (office and ASC) setting to produce transurethral resection of the prostate (TURP) like lesions—albeit with fewer complications than traditional methods. The objective of this article is to report the techniques we used to demonstrate its efficacy and safety of the Evolve Dual (biolitec Inc., East Longmeadow, MA, USA) system in an outpatient surgery type setting.

Key Words: photovaporization, benign prostatic hyperplasia, outpatient, 980-nm/1470-nm diode laser, in office

Introduction

Laser therapy has become an increasingly popular choice for resolving the lower urinary tract symptoms of benign prostatic hyperplasia (BPH). Introduced during the early 1990s,^{1,2} it results in a virtually bloodless operating field, permitting excellent visualization compared with transurethral resection of the prostate (TURP)³ and, thus, permitting a lower rate of complications and shorter hospital stay.⁴ The transurethral techniques and surgical landmarks used during laser surgery are similar to those used during TURP,⁴ which suggests a short learning curve for most practicing urologists. A recent

Accepted for publication March 2012

Address correspondence to Dr. Joseph V. DiTrolio, 556 Eagle Rock Avenue, Suite 204, Roseland, NJ 07068 USA

innovation in photovaporization of the prostate (PVP) technology is the Evolve laser system (biolitec, Inc., East Longmeadow, Mass).^{2,5} It results in excellent tissue ablation and hemostasis,^{1-3,5,6} and complication rates have been low.6 In numerous PVP studies which this device was used show considerable improvement in maximum urine flow (Qmax)^{2,3,5,7} postvoid residual (PVR) urine,^{3,5,7} and urinary retention (UR) was seen,² with minimal to no deterioration in erectile function.^{5,7} The Evolve laser system also allows for limited fluid absorption through venous sinuses,³ making it particularly suitable for patients with cardiac conditions, which often accompany BPH.8 Because it is effective under regional local anesthesia,9 the need for hospitalization is limited; excellent follow up results have been achieved in men hospitalized for as few as 57 to 24 hours.⁵ These characteristics suggest that the 980 nm/1470 nm laser system may be suitable for office settings.

Photoselective vaporization of the prostate in office and outpatient settings

BPH treatments performed at Urologic Associates of Montgomery County, a division of Academic Urology of PA, LLC in East Norriton, Pennsylvania, with an office based treatment protocol for the Evolve laser system and local anesthesia were reviewed. Additionally, cases were performed at The Stone Center of New Jersey LLC, Short Hills, New Jersey, an ambulatory care facility with anesthesiologist controlled IV sedation.

We reviewed medical records of 87 patients with BPH who underwent surgery in the offices of one urologist from Urologic Associates of Montgomery County in East Norriton Pennsylvania as well as 93 patients performed at The Stone Center of New Jersey. A broad range of comorbidities were included; the only exclusion criterion in New Jersey was an atonic neurogenic bladder. The non sedation setting in Pennsylvania also excluded patients with pacemakers and defibrillators. Preliminary findings suggest favorable improvement in symptoms and patient satisfaction in men.

Method and technique

Equipment

The Evolve Dual (980 nm/1470 nm) laser system, Figure 1, was set at 150W in continuous mode, with up to 200W of available energy, giving the physician the flexibility to increase or decrease the energy based on surgical needs. The energy can be changed at 1W or 5W increments any time the laser is not firing.



Figure 1. The Evolve Dual Laser System. This 980 nm/ 1470 nm laser system is highly portable, weighing < 78 pounds and using conventional power supplies (110V, 60 Hz); uses up to 200W of power, and offers both continuous or pulsed laser emission.

We used a 24 Fr continuous flow cystoscope fitted with a 30^o telescope and visual obturator for optimal visualization. We ensured that the cystoscope had a 7.5 Fr working channel for the Twister fiber (biolitec, East Longmeadow, MA, USA), Figure 2.

Preoperative patient preparation

All patients had an appropriate preoperative work up prior to consideration of the procedure.

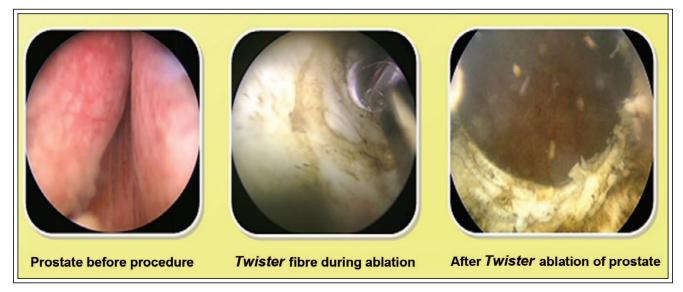

Figure 2. Lesion created using the Twister fiber. The Twister--a 600-µm end-fire fiber with a 300 tip--covered ~30% more of the surface contact area than the other fibers used, allowing us to easily create a TURP-like lesion (left).

General guidelines

Preoperative anesthesia

Patients were given Levaquin (levofloxacin) 500 mg to take 24 hours before the procedure. On the day of the procedure, they underwent a standard BPH work up, including a history and physical examination, and in some cases transrectal ultrasound of the prostate. Thirty to 60 minutes before the procedure, they were directed to empty their bladders and take an age appropriate dose of diazepam (> 75 y: 5 mg; ≤ 75 y: 10 mg) and oral Percocet (acetaminophen and oxycodone). Fifteen minutes before the procedure, 50 mL of cold 2% lidocaine was instilled into the drained bladder and the penis was clamped. We then administered 10 cc of 2% lidocaine gel intraurethrally and a combination of 1% lidocaine and 0.5% marcaine (30 mL each) transrectally to achieve prostatic and transurethral blockade.

In New Jersey, an office extension lease arrangement allowed for office based billing rates by the urologist. Anesthesiology billed separately for directing indicated sedation and pain management.

Preoperative anesthesia (Pennsylvania)

Patients were also given Levaquin (levofloxacin) 500 mg to take 24 hours before the procedure. On the day of the procedure, they too underwent a standard BPH work up, including updated history and physical examination. The surgeon here did not routinely perform transrectal ultrasound of the prostate in this setting. Ninety minutes before the procedure, the patients were instructed to take similar doses of both diazepam and oral Percocet.

This surgeon only administers 10 cc of 1% lidocaine gel intraurethrally to achieve adequate urethral analgesia. This surgeon achieves maximal analgesia by utilizing intraoperative iced saline throughout the entire procedure, along with a preoperative transurethral intraprostatic block with lidocaine (discussed in surgical procedure section).

Patient positioning

Each patient was prepped and draped for a standard cystoscopic procedure in the appropriate leg stirrups and fitted with safety glasses to prevent laser exposure.

Surgical procedure

Both surgeons began by inserting the outer sheath of the cystoscope into the urethra through the visual obturator followed by the laser bridge. After distending the bladder with iced saline solution, we moved the scope forward until its tip was in the bladder. At this point, an intraurethral prostatic block was performed through the cystoscope using a flexible needle to introduce 1% lidocaine into the gland was done in Pennsylvania. No further anesthetics were required in New Jersey.

Both surgeons then inserted the Twister laser fiber until it was near the tip of the scope and performed a preliminary cystoscopic examination. Beginning at the level of the bladder neck, we began vaporizing tissue from the surface of the median lobe, sweeping the fiber slowly and continuously in a gentle rotation movement in a 5 o'clock-to-7 o'clock direction, keeping the fiber in direct contact with prostatic tissue. When the median lobe was reduced, we proceeded to the right lateral lobe, using the same technique, and then to the left lateral lobe. A slow continuous motion assures hemostasis, constant reassessment prevents loss of position and possible trigonal or sphincteric injury. The anterior aspect of the prostate was always additionally vaporized by the surgeon in Pennsylvania.

Once it was felt that the procedure was complete, we retracted the cystoscope to the level of the verumontanum and looked toward the bladder neck to confirm the presence of a TURP-like cavity (sample cavity appears in Figure 2). The patient was then checked for hemostasis with irrigation off, fitted with a Foley catheter, and sent home with a 6 day supply of Levaquin (500 mg/d). Patients in Pennsylvania were only given an additional 2 days of Levaquin. Patients were to return the next day to have their catheters removed.

Discussion

Through the use of the Evolve laser systems, we have also seen a dramatic change in PVR, Qmax, IPSS, and QoL. Similar changes were also seen in men with large prostates, although their laser exposure time was somewhat longer. Complications were limited primarily to vesicular neck contracture and UR, respectively. Less than 2% of patients required TURP to correct complications.

With the Evolve laser systems, only one fiber was needed to perform each case, with the exception of one case where an additional fiber was used to treat an extremely large prostate. The second fiber was issued at no charge due to "biolitec One Fiber Guarantee".

Recovery nurses noted little to no bleeding postoperatively, this cut down on postop supplies to control bleeding, which is common with other laser or RF technologies.

Conclusion

The Evolve Dual (980 nm/1470 nm) laser system offers the benefits of a short learning curve, higher ablation rates, excellent hemostasis and portability. It also allows for excellent visualization of the surgical field, due to the bloodless nature of the procedure using the dual wavelengths. Additionally, we have observed and demonstrated that the Evolve Dual (980 nm/ 1470 nm) laser system has excellent efficacy and safety for use in either the office or ambulatory care facility, minimizing the need for inpatient procedures and hospitalization. These factors all point to an excellent surgical management of BPH, along with a tremendous reduction in the cost of care.

Disclosure

Dr. Brian D. Rosenthal is a consultant for biolitec, Inc. in East Longmeadow, MA, USA. Dr. Joseph V. DiTrolio - None.

References

- 1. Hollingsworth JM, Wei JT. Economic impact of surgical intervention in the treatment of benign prostatic hyperplasia. *Rev Urol* 2006;8(Suppl 3):S9-S15.
- 2. Ramos LM. High power 980 nm diode laser: preliminary results in the treatment of benign prostatic hyperplasia. *Arch Esp Urol* 2009; 62(2):125-130.
- 3. Ruszat R, Seitz M, Wyler SF et al. Prospective single-centre comparison of 120-W diode-pumped solid-state high-intensity system laser vaporization of the prostate and 200-W high-intensive diode-laser ablation of the prostate for treating benign prostatic hyperplasia. *BJU Int* 2009;104(6):820-825.
- 4. Chung DE, Te AE. New techniques for laser prostatectomy: an update. *Ther Adv Urol* 2009;1(2):85-97.
- Erol A, Cam K, Tekin A, Memik O, Coban S, Ozer Y. High power diode laser vaporization of the prostate: preliminary results for benign prostatic hyperplasia. J Urol 2009;182(3):1078-1082.
- Son H, Song SH, Paick JS. Current laser treatments for benign prostatic hyperplasia. *Korean J Urol* 2010;51(11):737-744.
- 7. Leonardi R. Preliminary results on selective light vaporization with the side-firing 980 nm diode laser in benign prostatic hyperplasia: an ejaculation sparing technique. [abstract]. *Prostate Cancer Prostatic Dis* 2009;12(3):277-280.
- O'Leary MP. Treatment and pharmacologic management of BPH in the context of common comorbidities. *Am J Manag Care* 2006; 12(Suppl 5):S129-S140.
- 9. Kedia KR. Local anesthesia during interstitial laser coagulation of the prostate. *Rev Urol* 2005;7(Suppl 9):S23-S28.